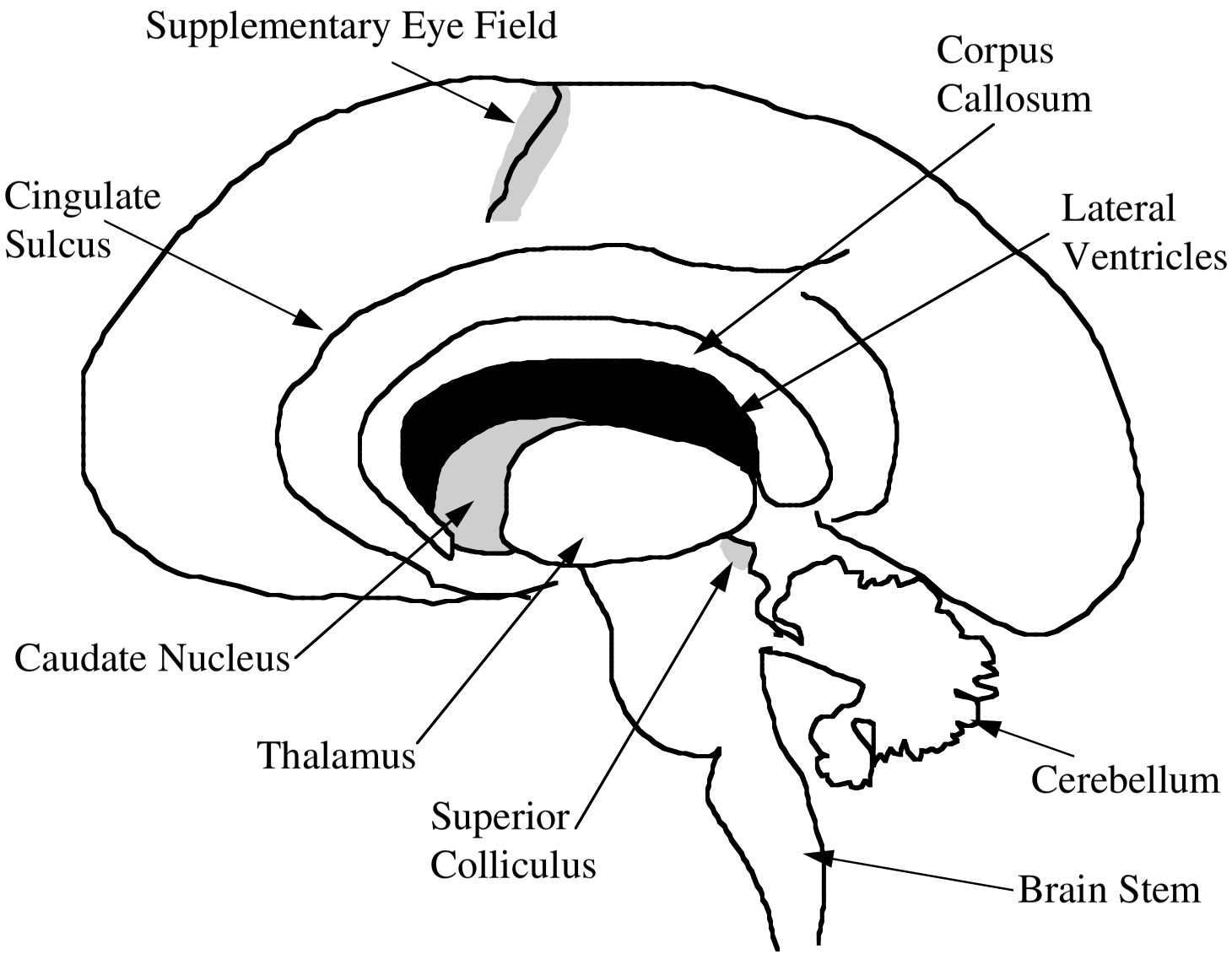
Supplementary Eye Field
Corpus
Callosum
Cingulate
Sulcus
Lateral
Ventricles
Caudate Nucleus
Thalamus
Superior
Colliculus
Cerebellum
Brain Stem